

http://journalrip.com

DOI: 10.15171/jrip.2016.42



# Journal of Renal Injury Prevention

# **Cross-fused renal ectopia associated with vesicoureteral reflux; a case report**



# Mitra Naseri\*

Pediatric Nephrology Department, Dr Sheikh Children Hospital, Mashhad University of Medical sciences, Mashhad, Iran

ARTICLEINFO	A B S T R A C T
<i>Article Type:</i> Case Report	Crossed renal ectopia is a rare urinary system anomaly which mostly is asymptomatic and is diagnosed incidentally. Urinary obstruction, infection, and neoplasia of the urinary system
<i>Article History:</i> Received: 28 May 2016 Accepted: 26 July 2016 Published online: 3 August 2016	and nephrolithiasis are main complications of this anomaly. A 6-year-old boy admitted to the hospital with colicky abdominal pain and nausea. Abdominal examination revealed tenderness in right lower quadrant. Urine analysis and culture were normal. Kidney ultrasonography showed right kidney in pelvis cavity with no kidney tissue in left side. TC 99- DMSA scan demonstrated no radiotracer accumulation in the normal renal area. Radiotracer accumulation was seen in the pelvis area with a deviation to the left. Voiding cystoureterogram revealed right sided grade II vesicoureteral reflux. Severe urological anomalies in children may be asymptomatic or have nonspecific symptoms such as abdominal pain.
<i>Keywords:</i> Complications Cross-fused renal ectopia Renal ectopia Urinary obstruction	

#### *Implication for health policy/practice/research/medical education:*

Significant urological anomalies in children frequently are asymptomatic. Ultrasonography suggested in children with recurrent abdominal pain or acute abdomen. Additionally, screning for urological anomalies by ultrasonography should be considered in prenatal period.

*Please cite this paper as:* Naseri M. Cross-fused renal ectopia associated with vesicoureteral reflux; a case report. J Renal Inj Prev. 2016;5(4):200-202. DOI: 10.15171/jrip.2016.42

# Introduction

Vesicoureteral reflux

Renal anomalies include agenesis, multiple kidneys, renal ectopia, and fusion defects. Crossed renal ectopia is one of the rarest urinary system anomalies with a male predominance of 3:2. Most cases are asymptomatic and are diagnosed incidentally (1,2). Symptomatic cases present by abdominal pain, hematuria, fever, urinary tract infection (UTI), hypertension, renal failure, a palpable abdominal mass (1) or anorectal malformation (2) usually in the third or fourth decade of life.

This anomaly predisposes patients to urinary obstruction, infection, and neoplasia of the urinary system and nephrolithiasis (1,3-5). Crossed ectopia is always associated with abnormally located ureters, but the ureter or ureters usually enter the bladder at the normal position (6).

# **Case Report**

A 6-year-old boy admitted in hospital with colicky abdominal pain and nausea from 5 days ago without urinary symptoms and no history of UTI in the past. Physical examination revealed mild abdominal tenderness in right lower quadrant without any rebound tenderness. Urine analysis and culture, and serum creatinine (Cr) level were normal (Cr=0.6 mg/dL). Abdominal ultrasonography showed right kidney in pelvis cavity with no kidney tissue in left side (Figure 1). In renal scintigram (TC 99-DMSA scan) there was no radiotracer accumulation in the normal renal area. Bizarre shape radiotracer accumulation was seen in the pelvis area slightly deviated to the left side that represented renal tissue. Measuring differential left and right renal tissues uptakes were not possible. The scan pattern suggested cross-fused ectopic kidneys localized



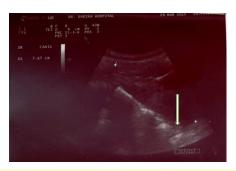

**Figure 1.** Abdominal ultrasonography which demonstrated right kidney in pelvis cavity with no kidney tissue in left side.

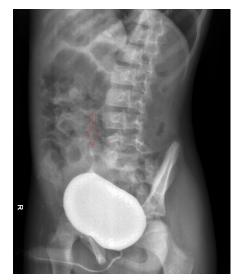

**Figure 2.** Voiding cystourethrography (VCUG) of the patient: grade II vesicoureteral reflux (VUR) in right kidney with normal bladder and urethra.

in pelvic region (Figure 2). Voiding cystoureterogram (VCUG) was performed to rule out association with vesicoureteral reflux (VUR). It showed grade II right sided VUR with normal bladder and urethra (Figure 3).

# Discussion

Abnormal development of the ureteric bud and metanephric blastema during the fourth to eighth weeks of gestation seems result to crossed fused renal ectopia anomaly (2). The fusion abnormalities are clinically significant because half of cases complicated by obstruction, infections and nephrolithiasis. Left to right crossover occurs more frequently and the upper pole of the crossed ectopic kidney is fused to the lower pole of the normally located kidney in most instances. In our case a left to right cross-fused ectopia was detected with no complication (urinary obstruction, UTI or stone formation).

Although the exact incidence of this anomaly is not known because majority of patients are asymptomatic, a prevalence of 1:2000 to 1:7000 has been found in autopsy series (7,8). Boyan et al (1) reported two male adults with left-to-right inferior crossed renal ectopia with fusion;

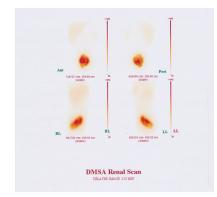

Figure 3. TC 99 DMSA scan in our patient which showed crossfused ectopic kidneys localized in pelvic region.

both had a history of chronic abdominal pain. Like our subject in cases reported by Solanki et al (2) VUR found in 4 of 6 patients cases. All of their patients were diagnosed in childhood period (up to age 10 years ). Two patients were asymptomatic, 2 cases were found during investigation for anorectal anomalies, one case presented by vomiting and abdominal pain and other had recurrent UTI. Although stone formation is one of the most common complication in patients with cross fused ectopia (3-5), our case had no evidence of nephrolithiasis in kidney-bladder ultrasonography.

Urological anomalies reported with cross-fused renal ectpoia are ureteropelvic junction (UPJ) obstruction, VUR and ectopic ureteroceles and rarely multicystic dysplastic kidney (7-9). There are no guidelines for the management of crossed fused renal ectopia. The fused renal units do not need to be separated and treatment depends on patient's problems and associated complications.

As our subject did not need to surgical intervention, we did not recommend doing abdominal CT scan to be avoided radiation exposure. Abdominal CT scan can provide better information about degree of renal fusion. Our case is interesting since TC99 DMSA scan indicated presence of severe fusion of renal tissues, because it was impossible to define the differential renal function of each kidneys due to overlapping of the kidneys' tissues. Despite severe fusion that usually results to urinary stasis or obstruction, ultrasonography did not show evidence of obstructive uropathy or nephrolithiasis.

#### Conclusion

Here we report a case of cross fused renal ectpoia who presented by symptoms mimicking acute abdomen. It was interesting while in addition to fused renal ectpoia, no evidence of urinary obstruction in kidney ultrasonography or stone formation was existed.

Severe urological anomalies in children may be asymptomatic or present with unspecific symptoms. In children who complain of chronic vague abdominal pain or those with acute or recurrent abdominal pain, imaging study for screening of renal anomalies or their complications (such as nephrolithiasis) is suggested.

#### Naseri M et al

#### Acknowledgements

The author would like to appreciate Dr. Bostani (nuclear physician), Dr. Hebrani and Dr. Alamdaran (radiologist) for their advocated help.

# Author's contribution

MN was the single author of the paper.

# **Conflicts of interest**

The author declared no competing interests.

# **Ethical considerations**

Ethical issues (including plagiarism, data fabrication, double publication) have been completely observed by authors.

#### **Funding/Support**

None.

#### References

- Boyan N, Kubat H, Uzum A. Crossed renal ectopia with fusion: report of two patients. Clin Anat. 2007;20:699-702. doi: 10.1002/ca.20464.
- 2. Solanki S, Bhatnagar V, Gupta AK, Kumar R. Crossed fused renal ectopia: Challenges in diagnosis and

management. J Indian Assoc Pediatr Surg. 2013;18:7–10. doi: 10.4103/0971-9261.107006.

- Taslim BB, Abdulwasiu BA, Olusegun S, Oluwatoyin AC, Omolara MM. Crossed renal ectopia coexisting with nephrolithiasis in a young Nigerian man. Arab J Nephrol Transplant. 2012;5:107-10.
- Resorlu M, Kabar M, Resorlu B, Doluoglu OG, Kilinc MF, Karakan T. Retrograde intra-renal surgery in crossfused ectopic kidney. Urology. 2015;85:5-6. doi: 10.1016/j. urology.2014.10.013.
- Iwasaki M, Nakada T, Katayama T. A case report of crossed renal ectopia with renal stone. Hinyokika Kiyo. 1988;34:1425-9.
- Sood R, Truong MX, Rossleigh MA, Kainer G. Renal scintigraphy unraveled the diagnostic dilemma of antenatal hydronephrotic solitary kidney -crossed renal ectopia. Clin Nucl Med. 2005;30:621-2.
- 7. Patel TV, Singh AK. Crossed fused ectopia of the kidneys. Kidney Int. 2008;73:662. doi: 10.1038/sj.ki.5002418.
- Narci A, Korkmaz M, Karakus M, Sen TA, Surer I, Cetinkursun S. Cross ectopic multicystic dysplastic kidney with ureterocele in nonectopic site. Can Urol Assoc J. 2010; 4:E61-3.
- Türkvatan A, Ölçer, T, Cumhur T. Multidetector CT urography of renal fusion anomalies. Diagn Interv Radiol. 2009;15:127-34.

**Copyright** © 2016 The Author(s); Published by Nickan Research Institute. This is an open-access article distributed under the terms of the Creative Commons Attribution License (http://creativecommons.org/licenses/by/4.0), which permits unrestricted use, distribution, and reproduction in any medium, provided the original work is properly cited.